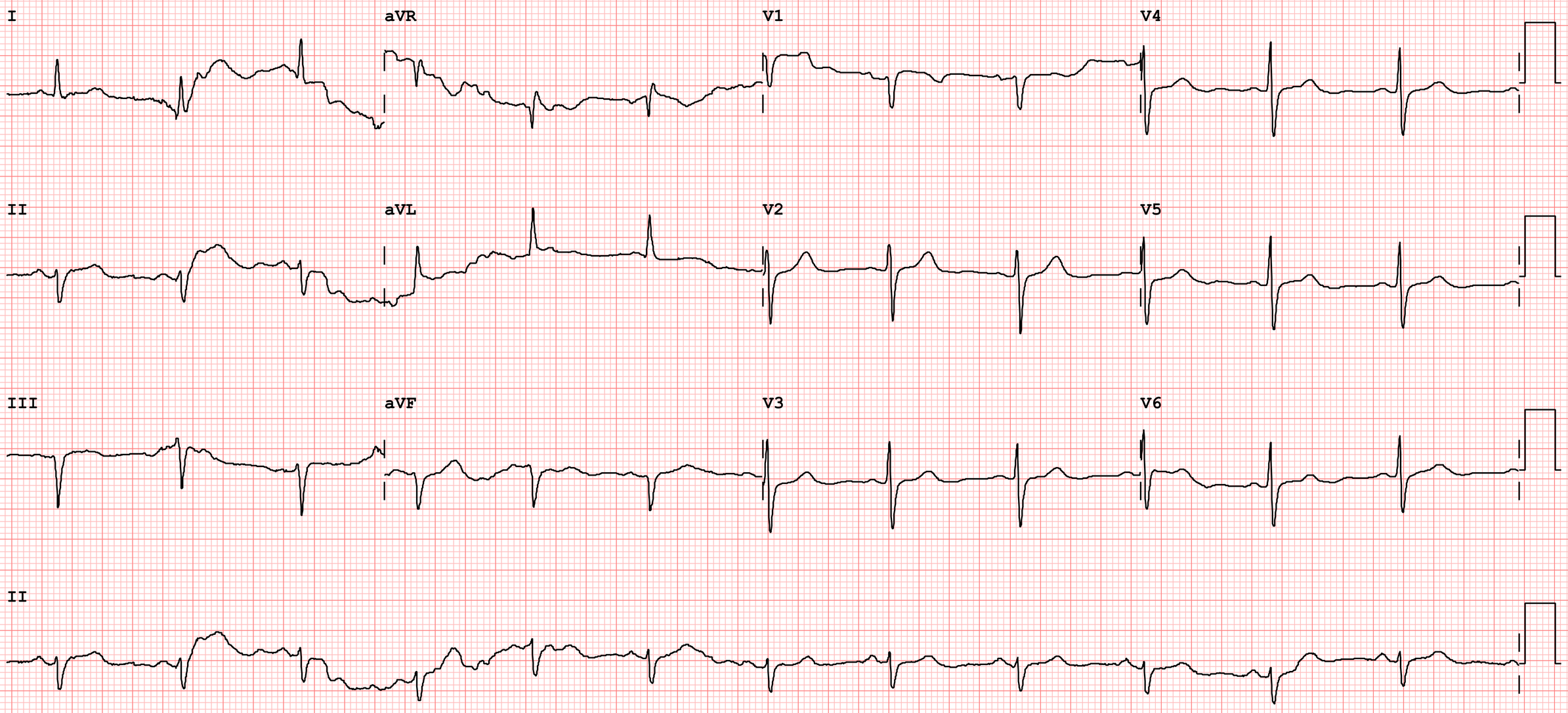
NALLA CHANDRAREDDY 30/12/2020 11:37:00

76 Years Male SRINIVASA HEART CENTRE,HNK,WGL.

Rate	73	. SINUS RHYTHM.....normal P axis, V-rate 50- 99
RR	822	. ABNORMAL R-WAVE PROGRESSION, LATE TRANSITION.....QRS area<0 in V5/V6
PR	146	. INFERIOR INFARCT, OLD.....Q >35mS, II III aVF
QRSD	107	. LATERAL LEADS ARE ALSO INVOLVED.....lat Q or ST-T abnormalities
QT	430	. BASELINE WANDER IN LEAD(S) V1,V2,V3,V4,V5,V6
QTcB	474	
QTcF	459	
--AXIS--		
P	25	
QRS	-59	
T	88	

- ABNORMAL ECG -

12 Lead; Standard Placement Unconfirmed Diagnosis



Device: Speed: 25 mm/sec Limb: 10 mm/mV Chest: 10.0 mm/mV F 60~ 0.15-150 Hz 100B CL P?